



Man vs: The wild animals of Big Sky Country

D.H. Angell, RN, CFRN
Billings Clinic MedFlight

Behavioral Objectives

- Flight nursing challenges unique to Montana
- Injuries sustained in wild animal attacks
- Specific treatment techniques used wild animal attacks



My Backyard



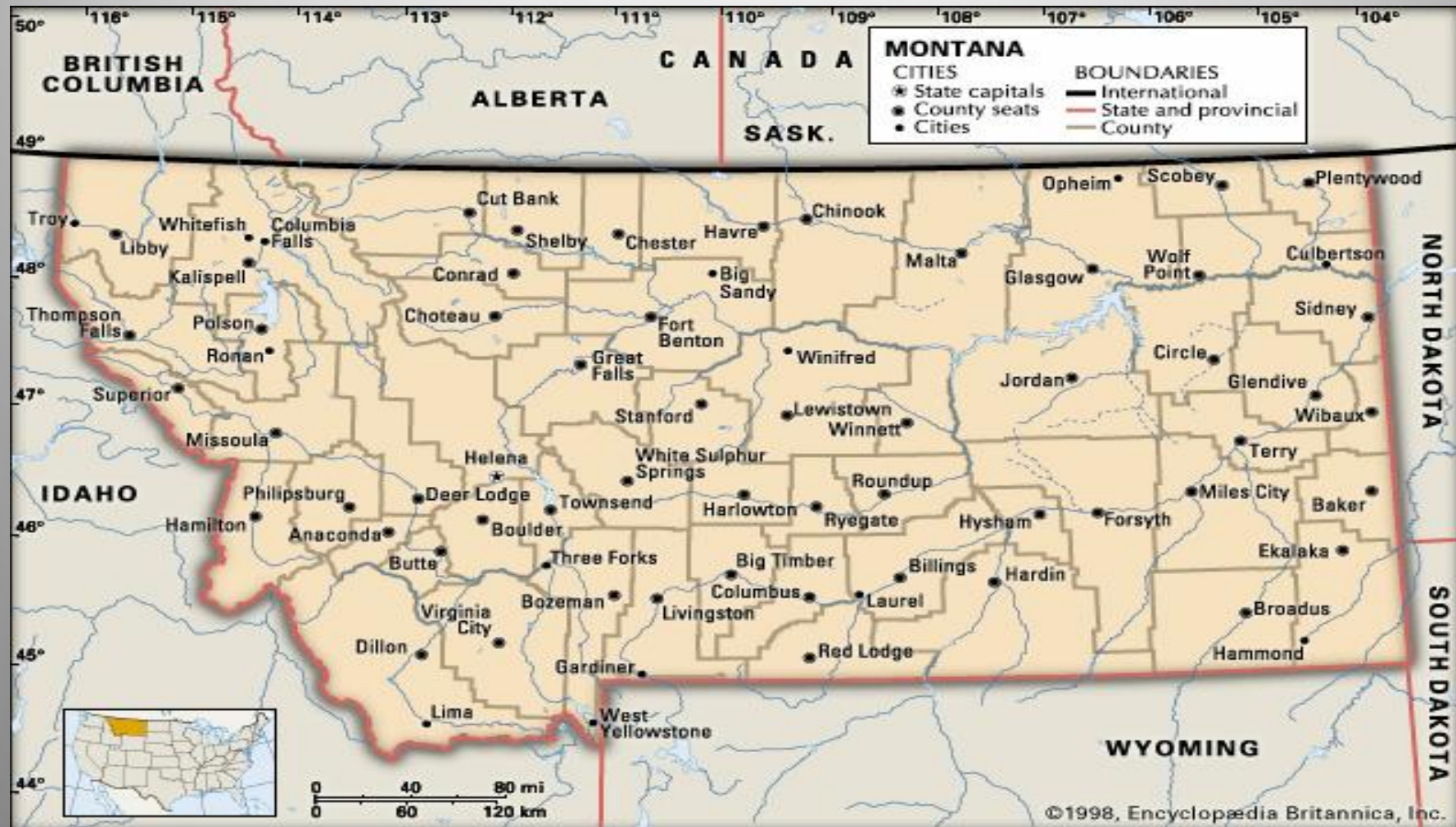

Population Distributions



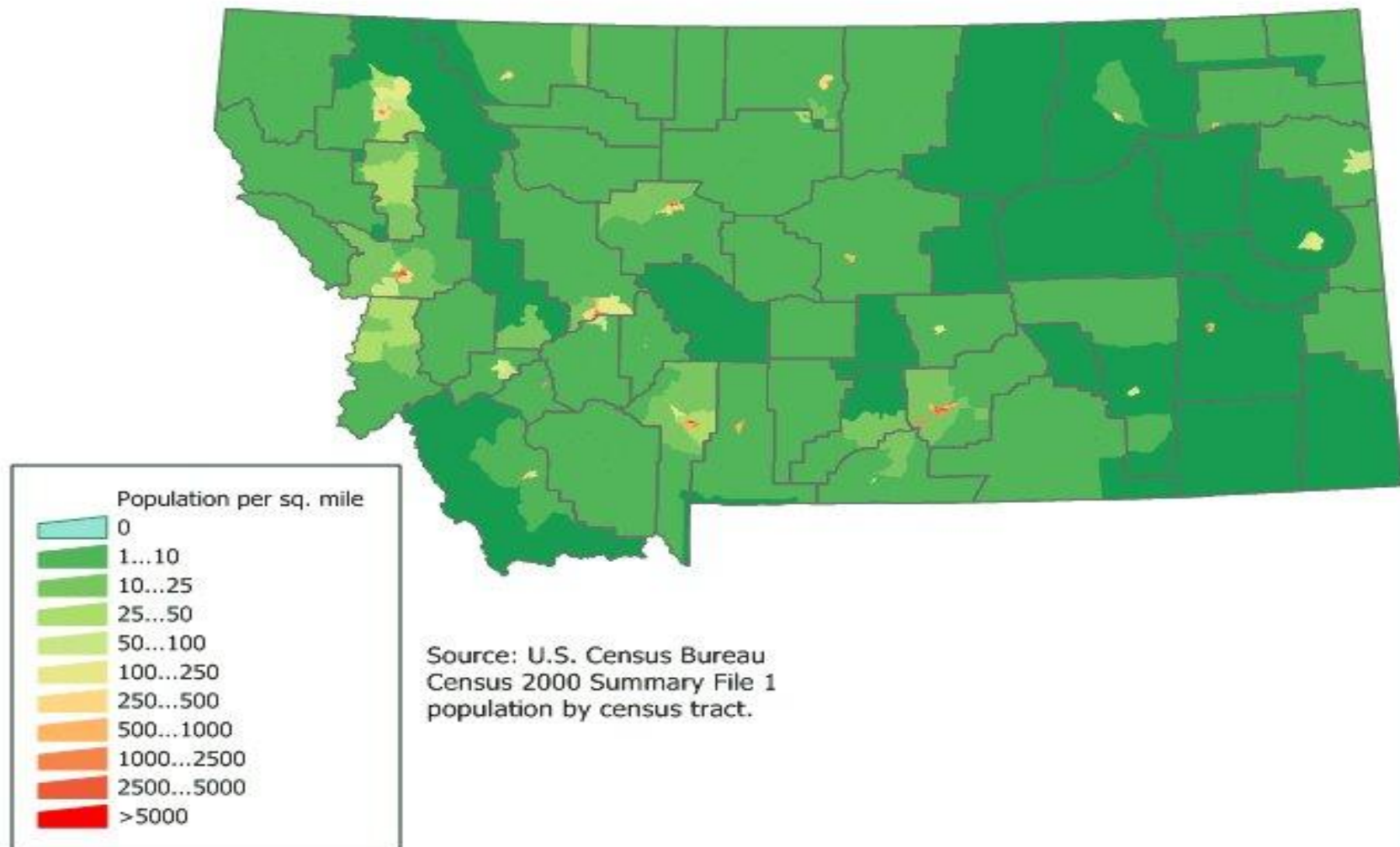

How Bis is Big Sky Country

- Montana vs: Massachusetts



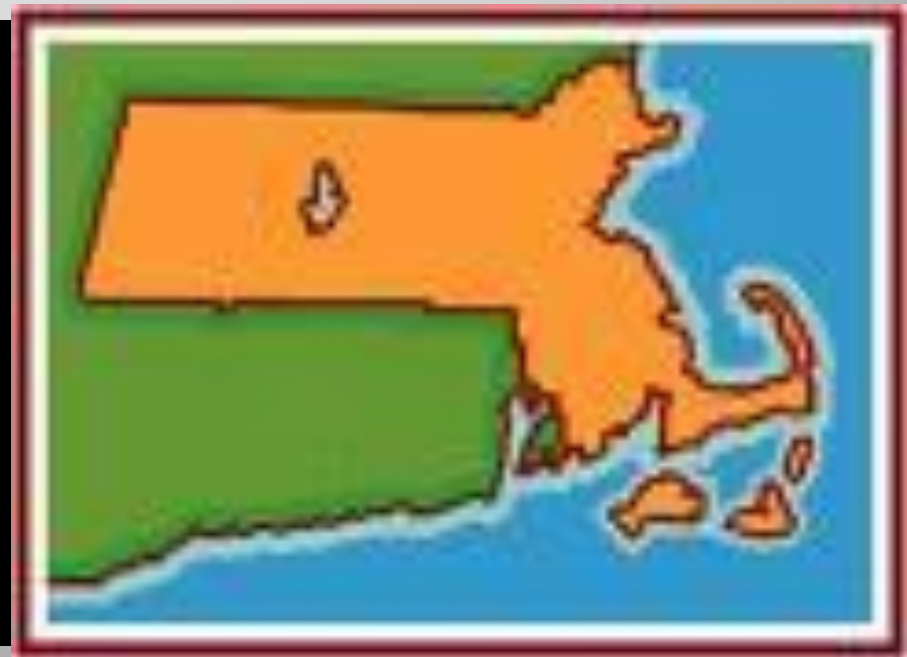

Where to find Healthcare

- EMS, the front line
- Hospitals and Trauma Designations
- Availability of Services
- Flight Teams
- Distance

The Golden Hour Montana Style

- The Golden Hour
- The Golden Hour...Montana Style



Why are people attacked

- Encroachment
- Perception vs: Reality
- Attitude
- Food Chain
- Gun Fire



Say Hello to my little friends!



Ursus Arctos Horribilis

The North American Grizzly

- Distribution
- Description
- Diet
- Speed
- Predators



Alces Alces

The Shiras Moose

- Distribution
- Description
- Diet
- Horns
- Behavior



Crotalus Viridus

The Prairie Rattlesnake



- Distribution
- Description
- Diet
- Fangs and Venom
- Facts and Myths

Any day is a good for FISHING

55 y/o Male

- Drinking and Fishing
- Untrained Snake Handler
- Delay in seeking care
- Critical Access without Anti-Venom

HOLY @\$%&

- Staff and Capabilities limited
- Pre-Arrest GCS 1-1-1
- ABC/ACLS/Pressors/
AntiVenom
- Transport



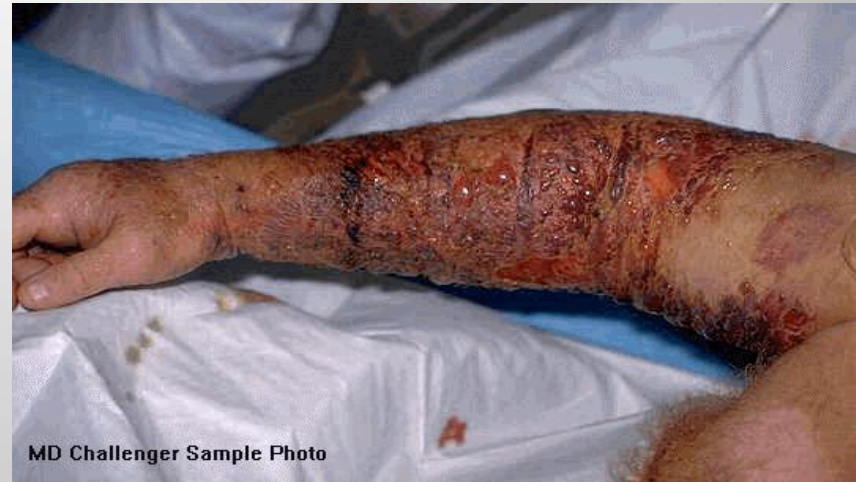

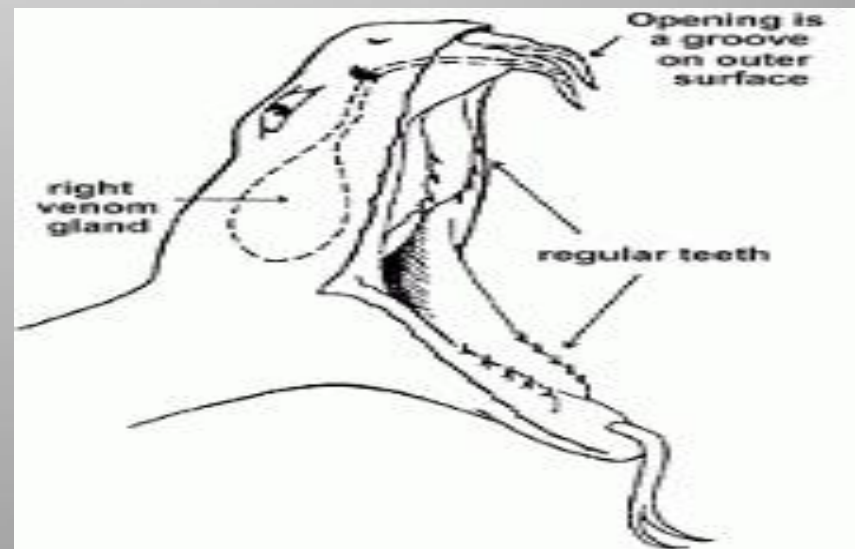

Rattlesnake Envenomation Algorithm

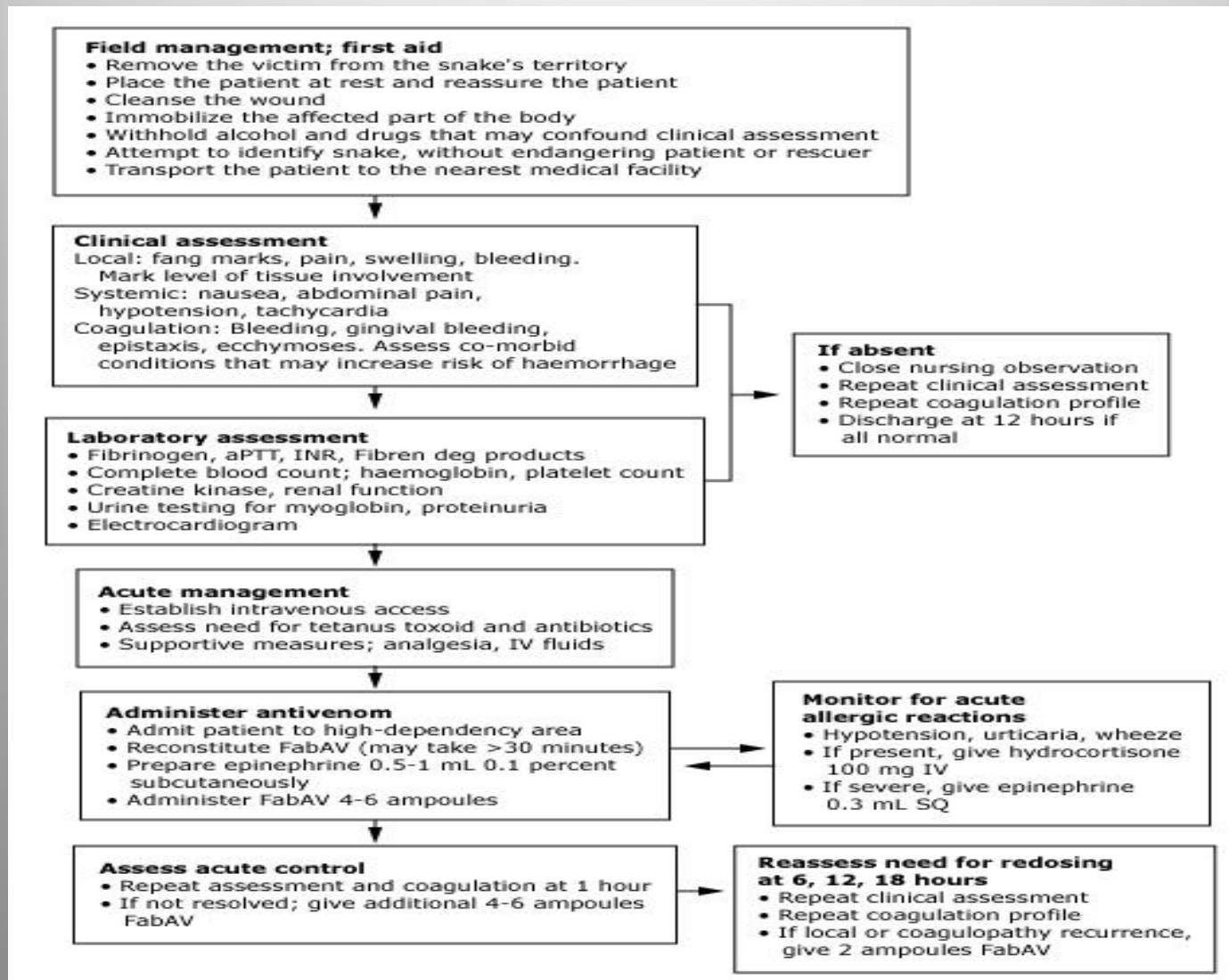

“The patient is in great peril”

- A-B-C
- Labs
- CroFab
- Renal Failure and DIC



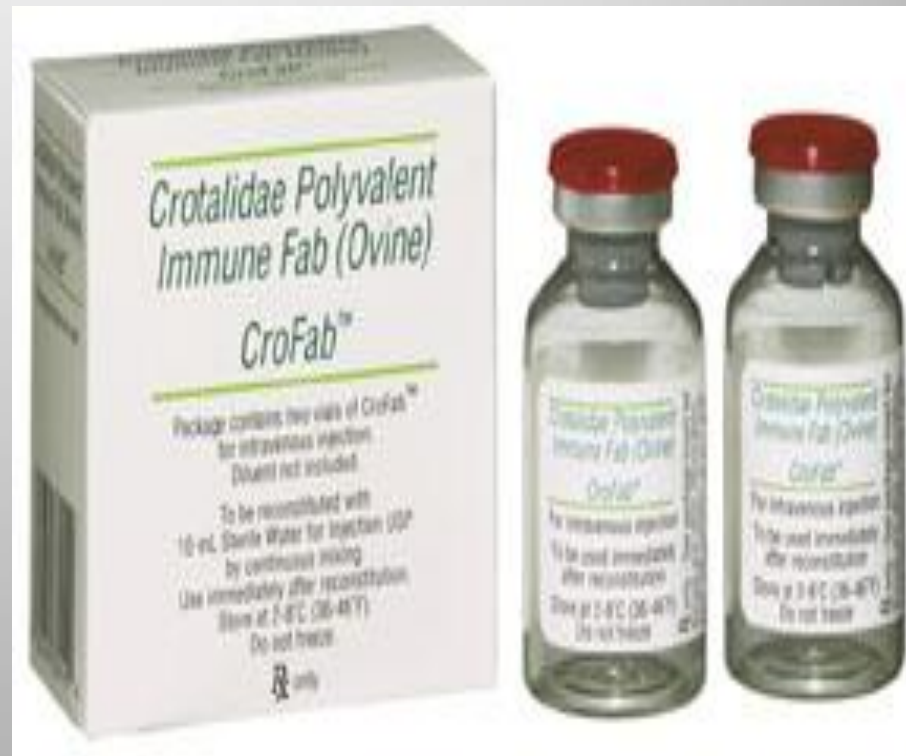

“I thought I would die!”



60 y/o Female

- Remote Wilderness
- Bull Moose
- Awake and Alert
- POV/EMS/ER

Penetrating Neck Trauma Algorithm



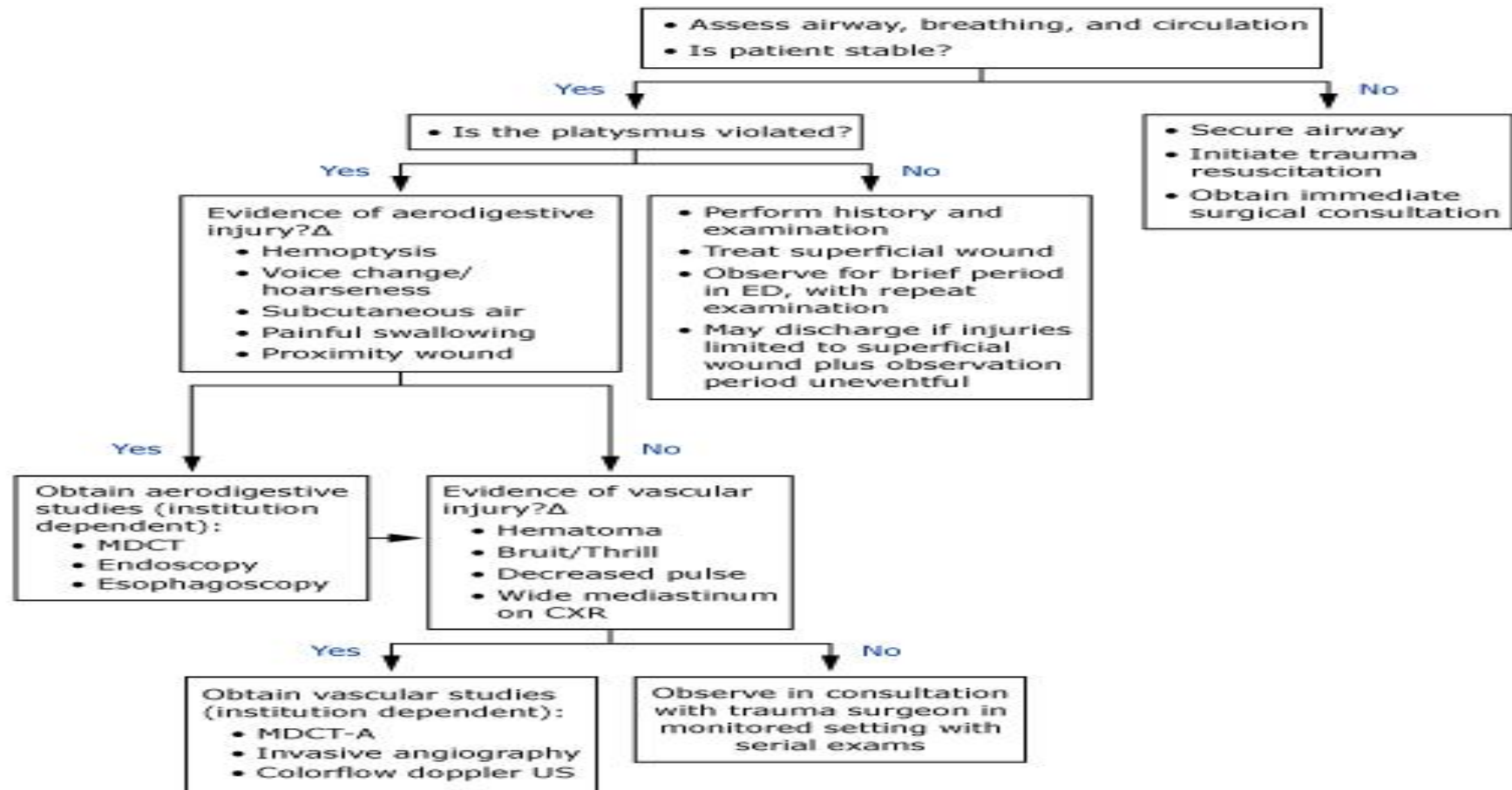

* Please note that in select institutions patients with PNI (especially zone II injuries) undergo mandatory surgical exploration and ancillary diagnostic testing is not performed in the ED.

Δ Careful physical examination can miss important injuries. Obtain diagnostic imaging if there is the slightest concern about occult injury.

Lateral Neck CT



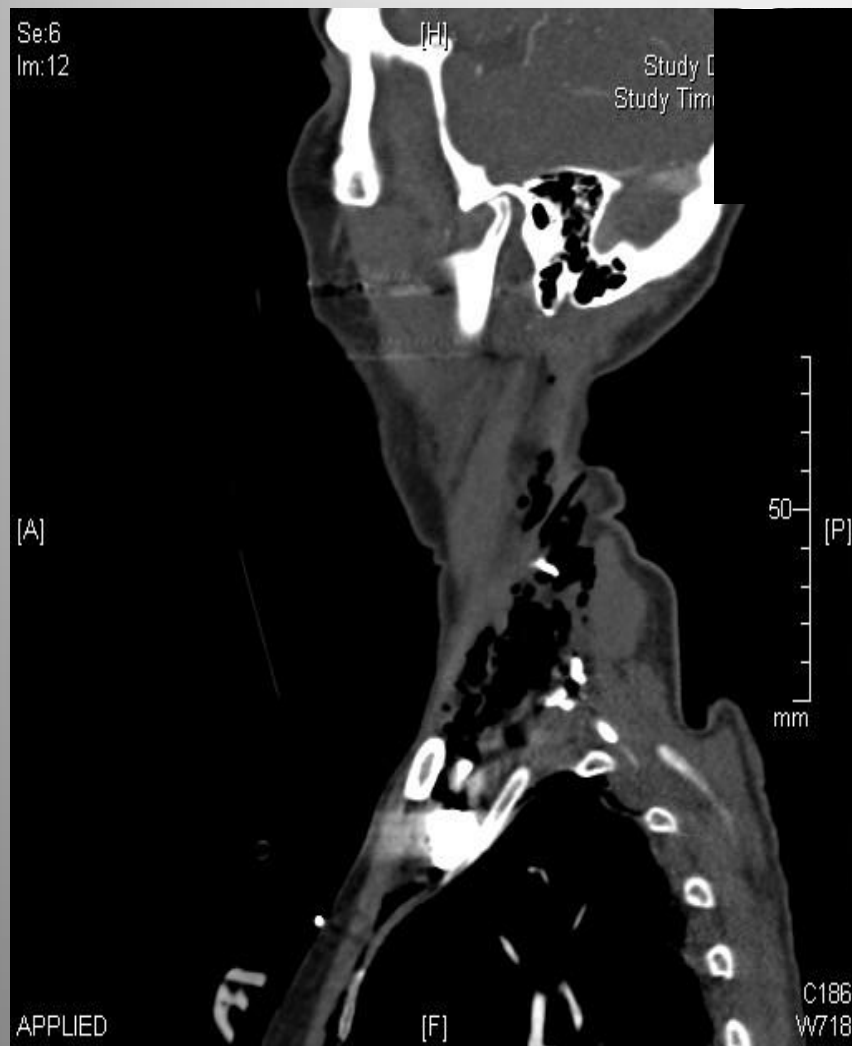

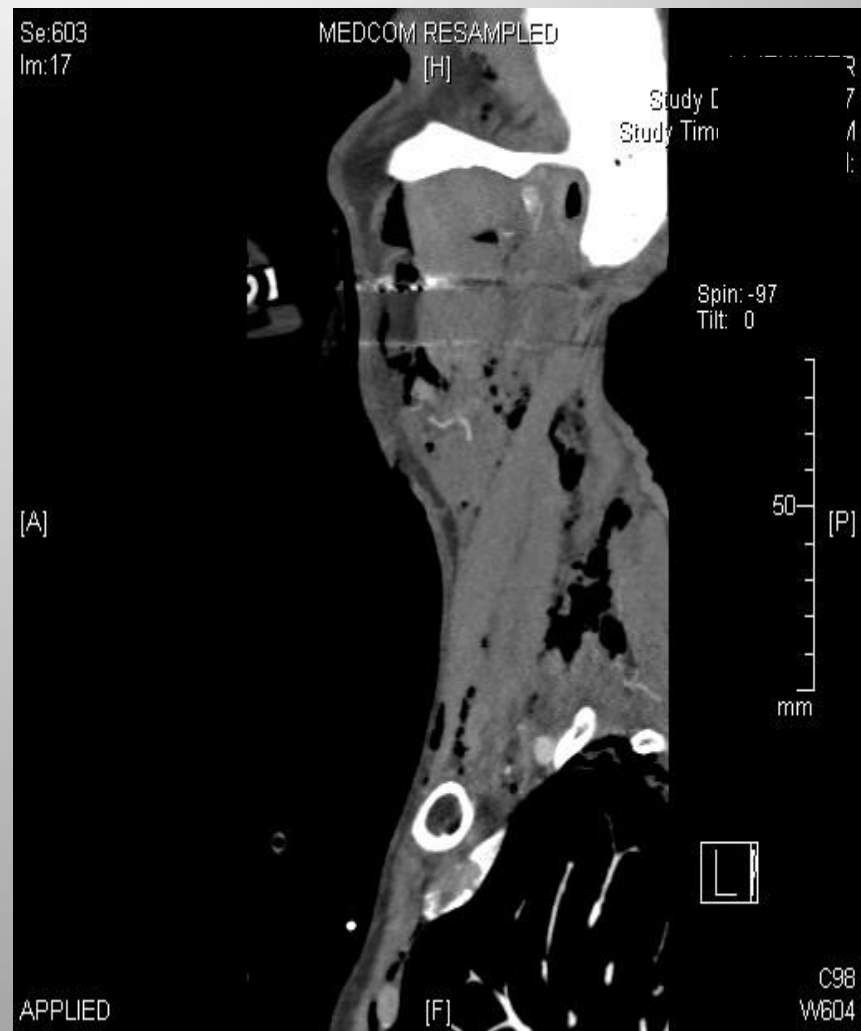

Neck Zones



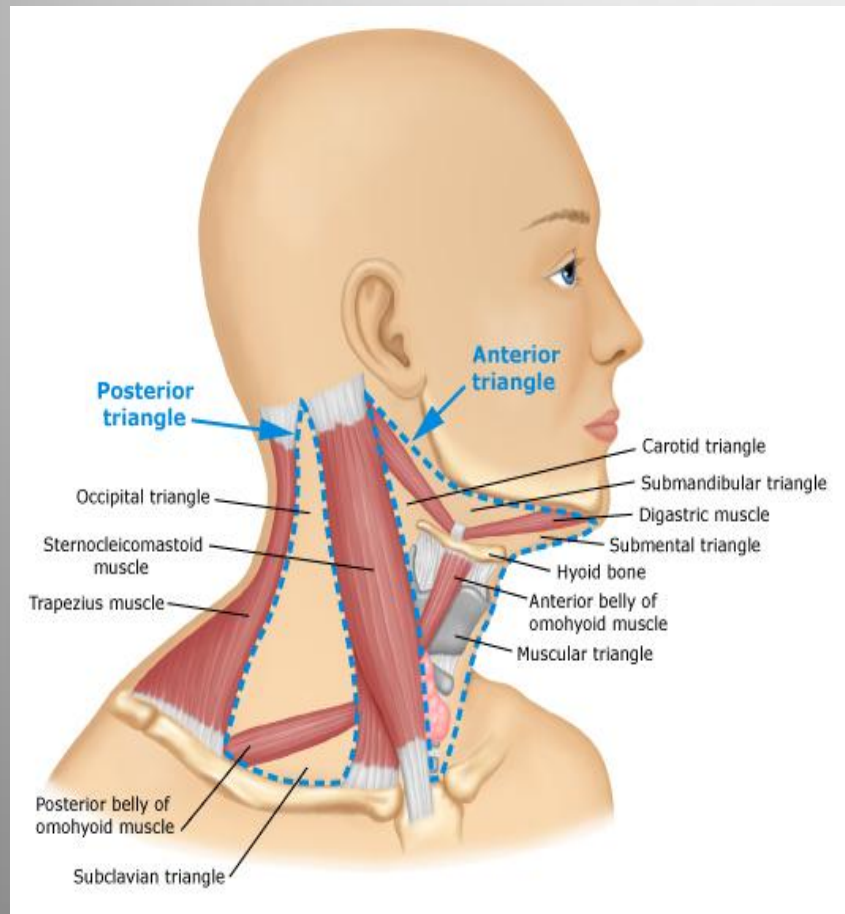

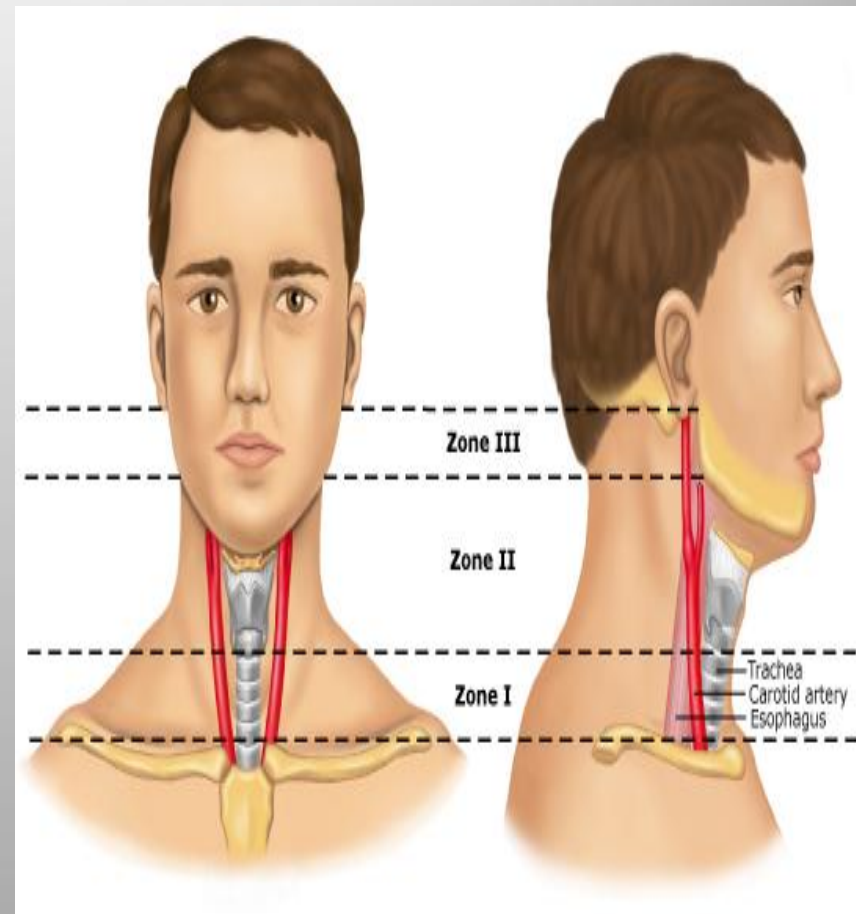

“Minding my own business”

52 y/o Male

- Western Montana
- Recent Deer kills site
- POV/EMS/ER
- Airway, Breathing, CHOPPER!

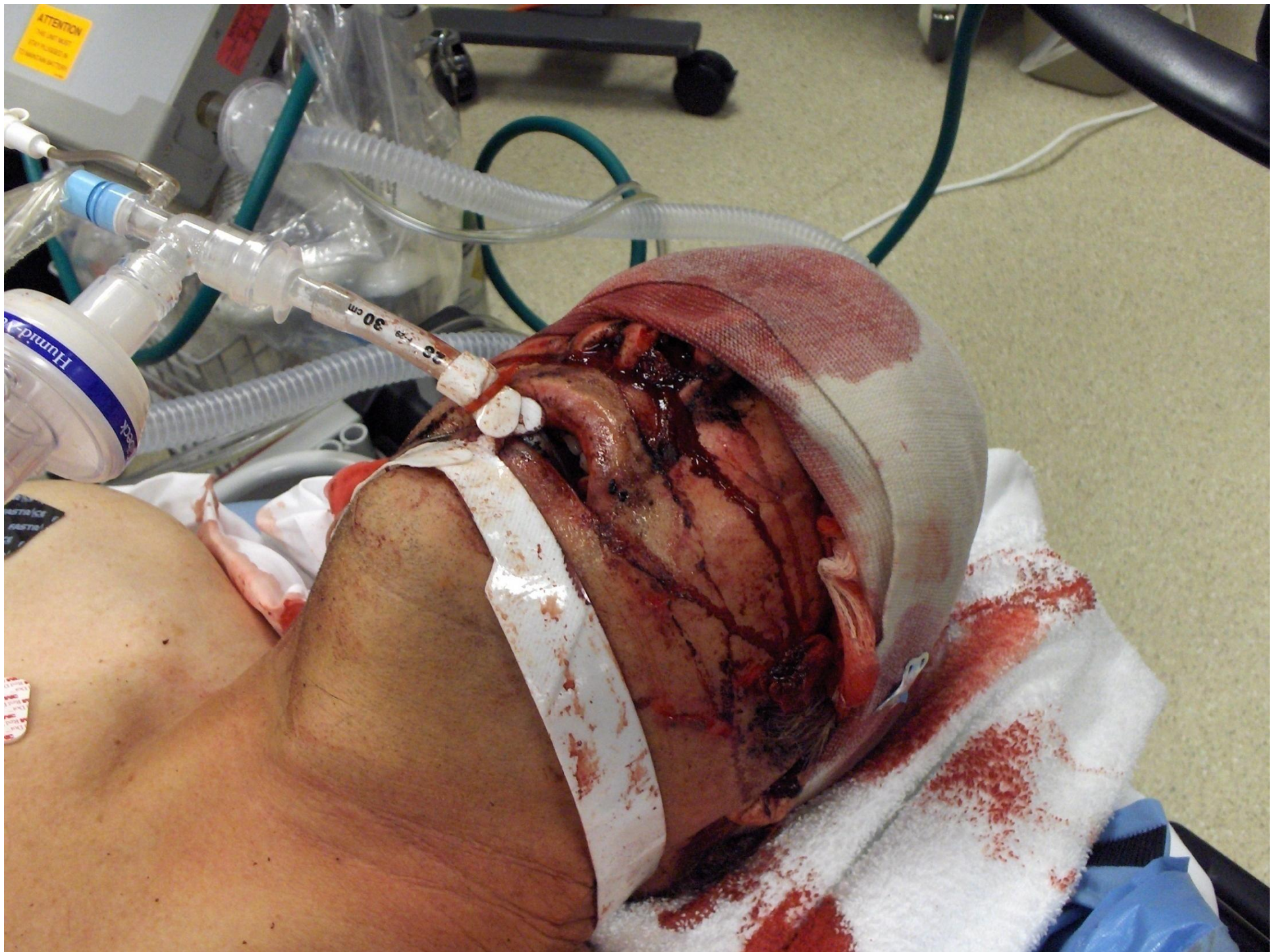

Trauma and Difficult Airway Algorithms



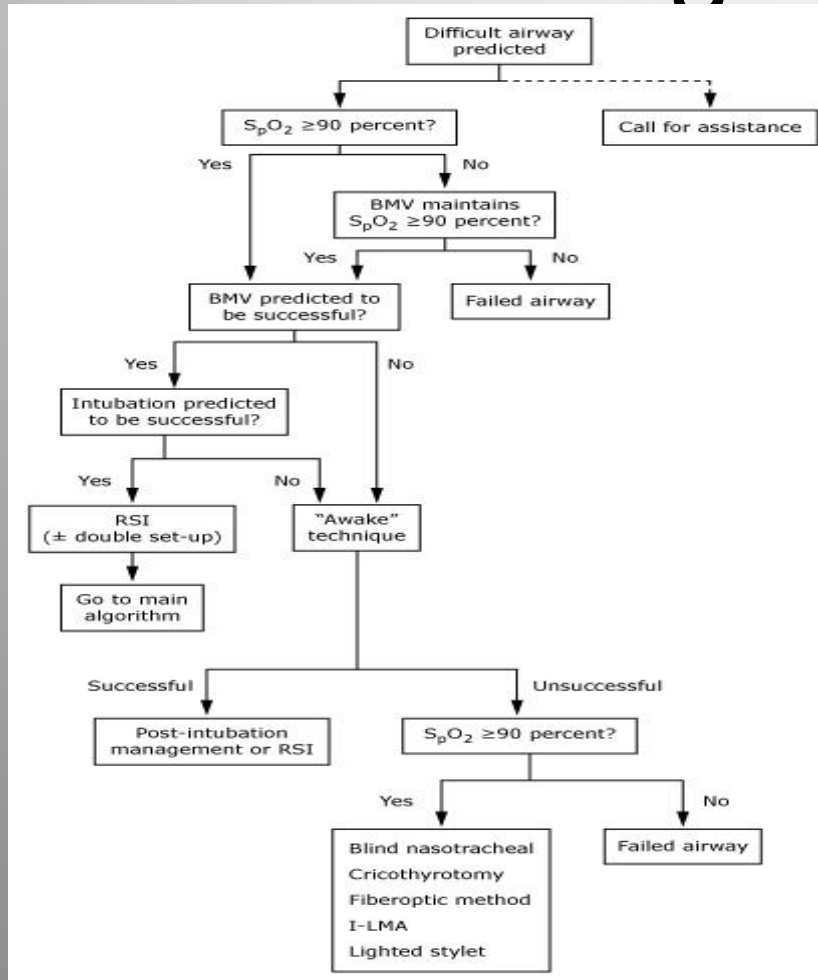

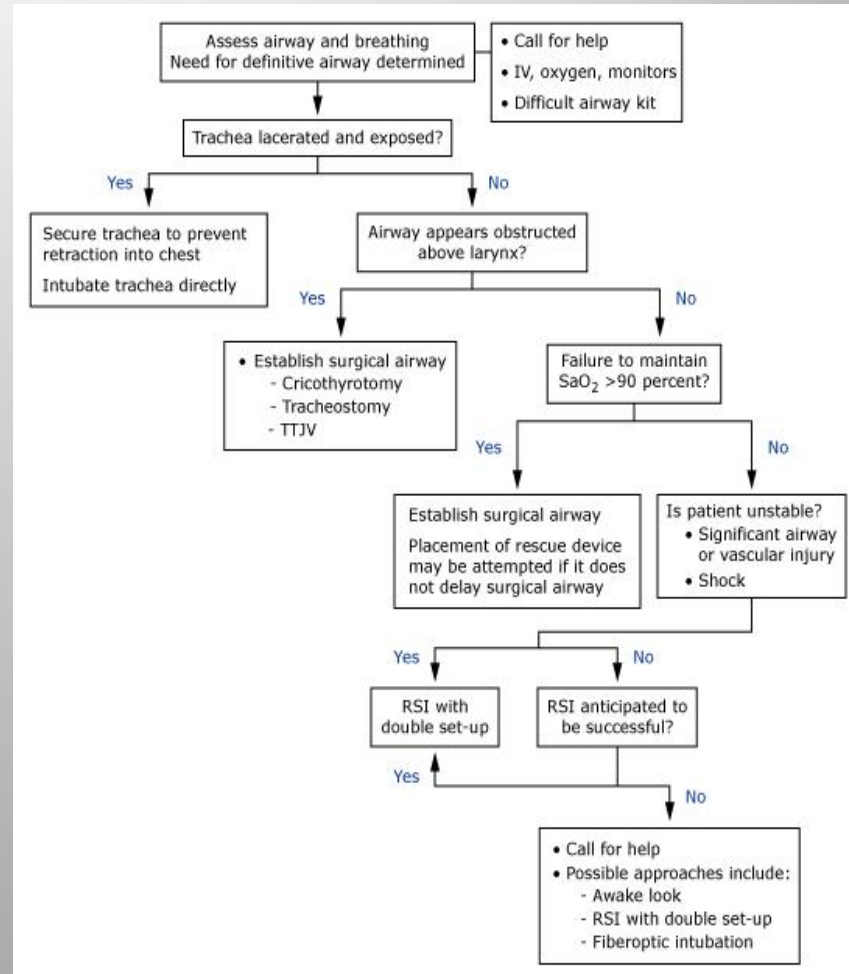

To expose or not expose ?



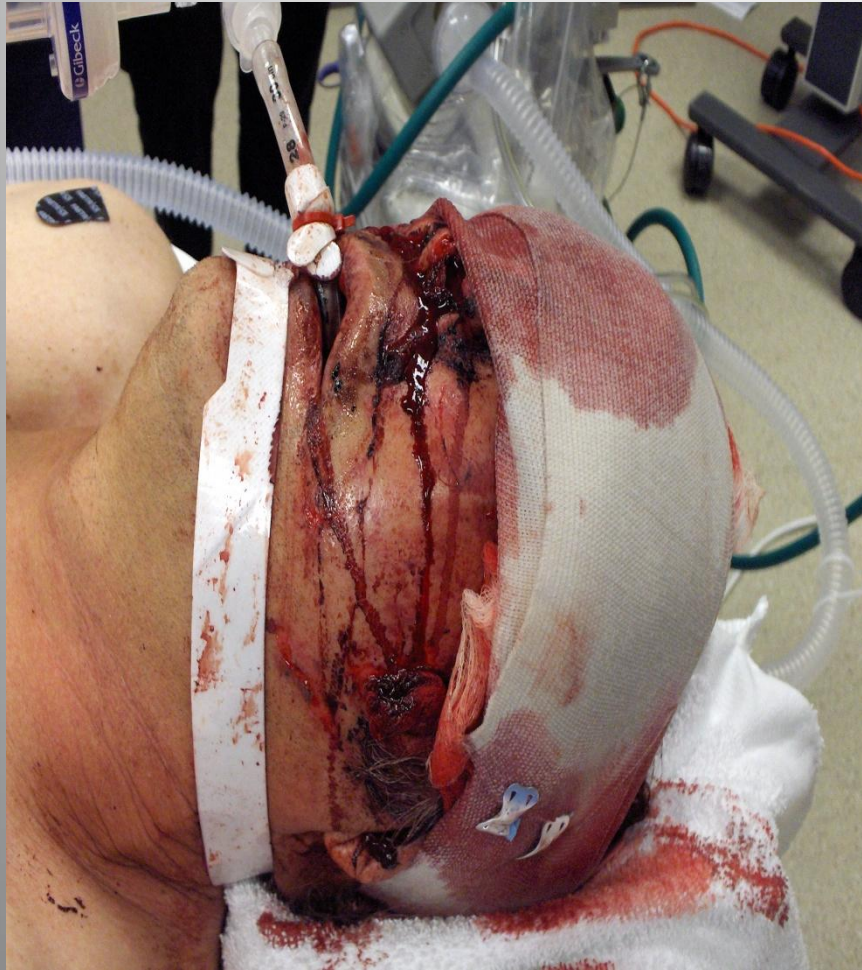

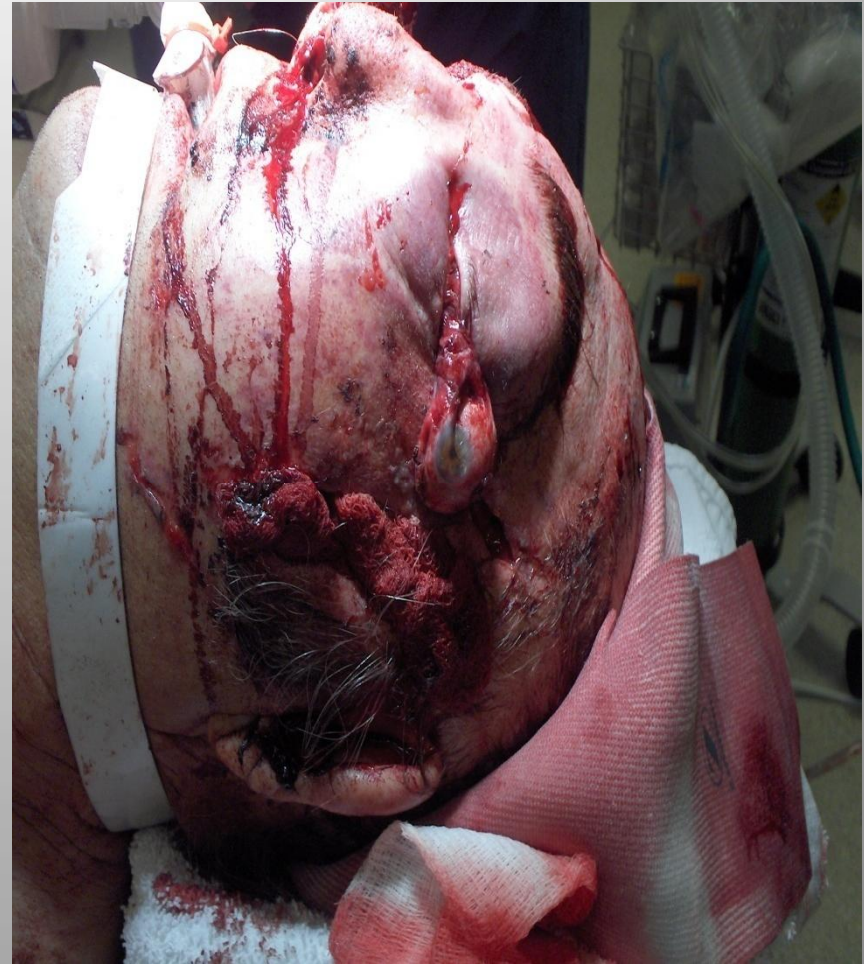

Soft Tissue NIGHTMARE!



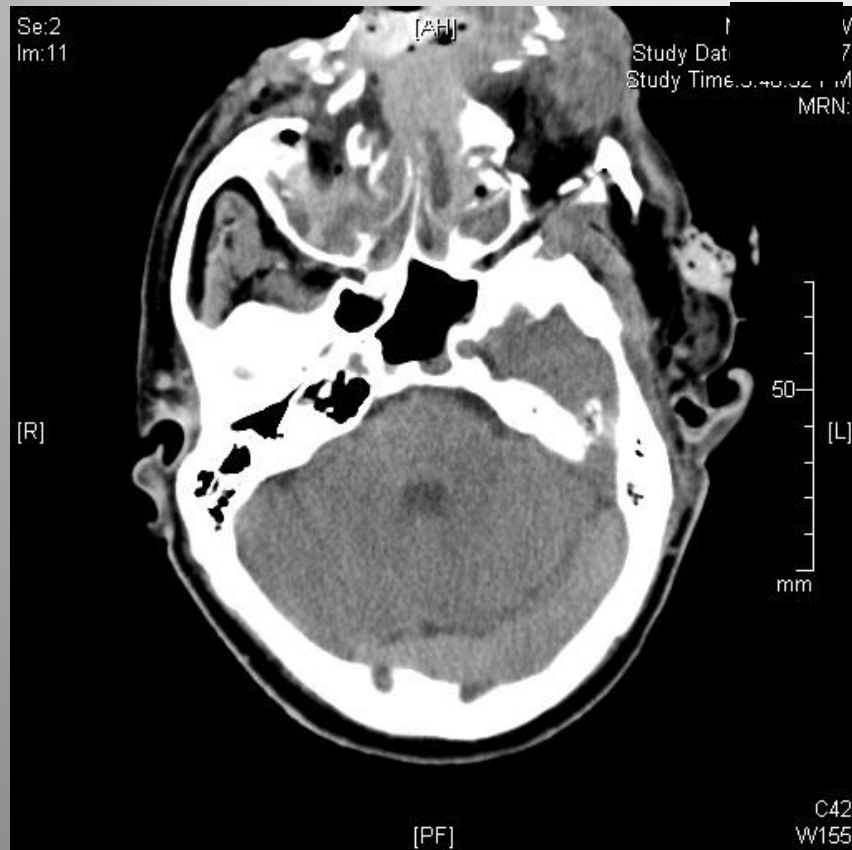

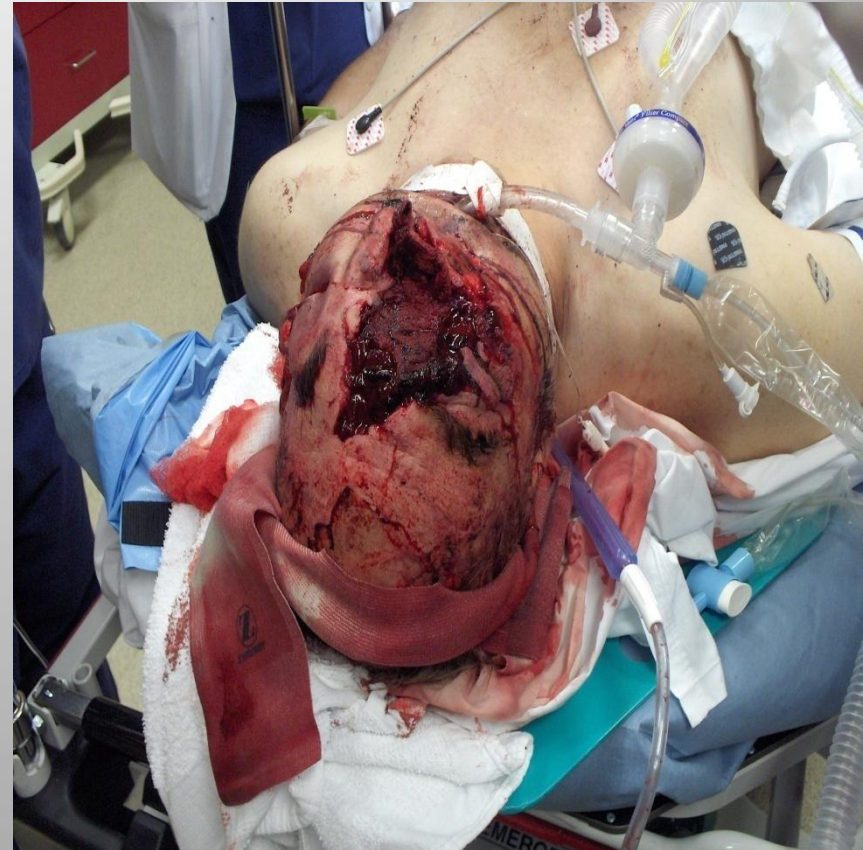

Airway, Breathing and Bleeding



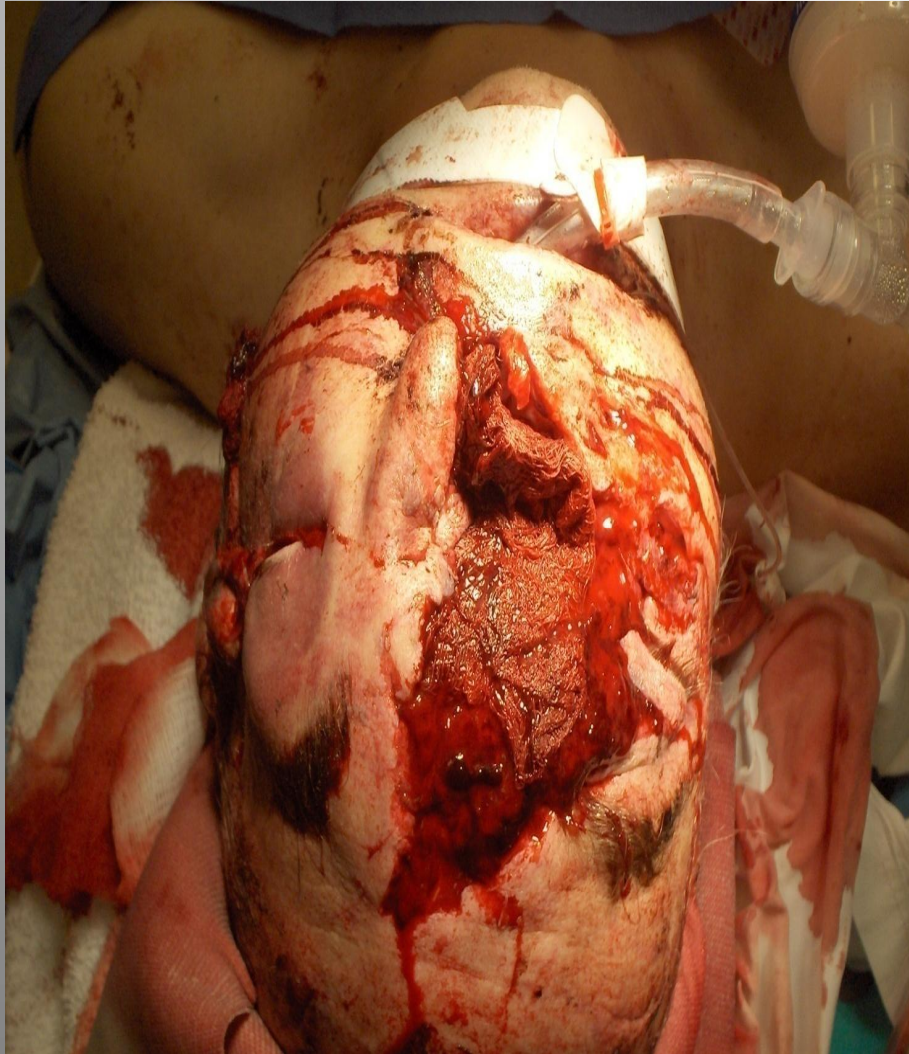

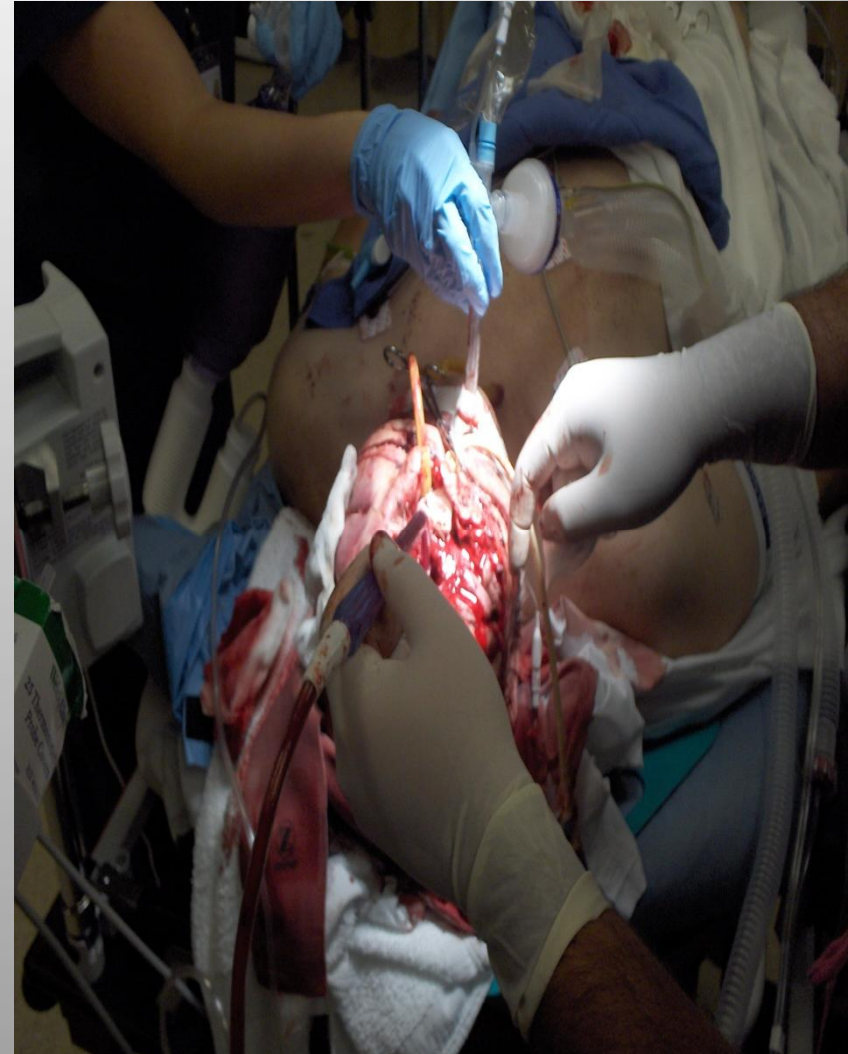

Cranio-Facial Trauma at its WORST



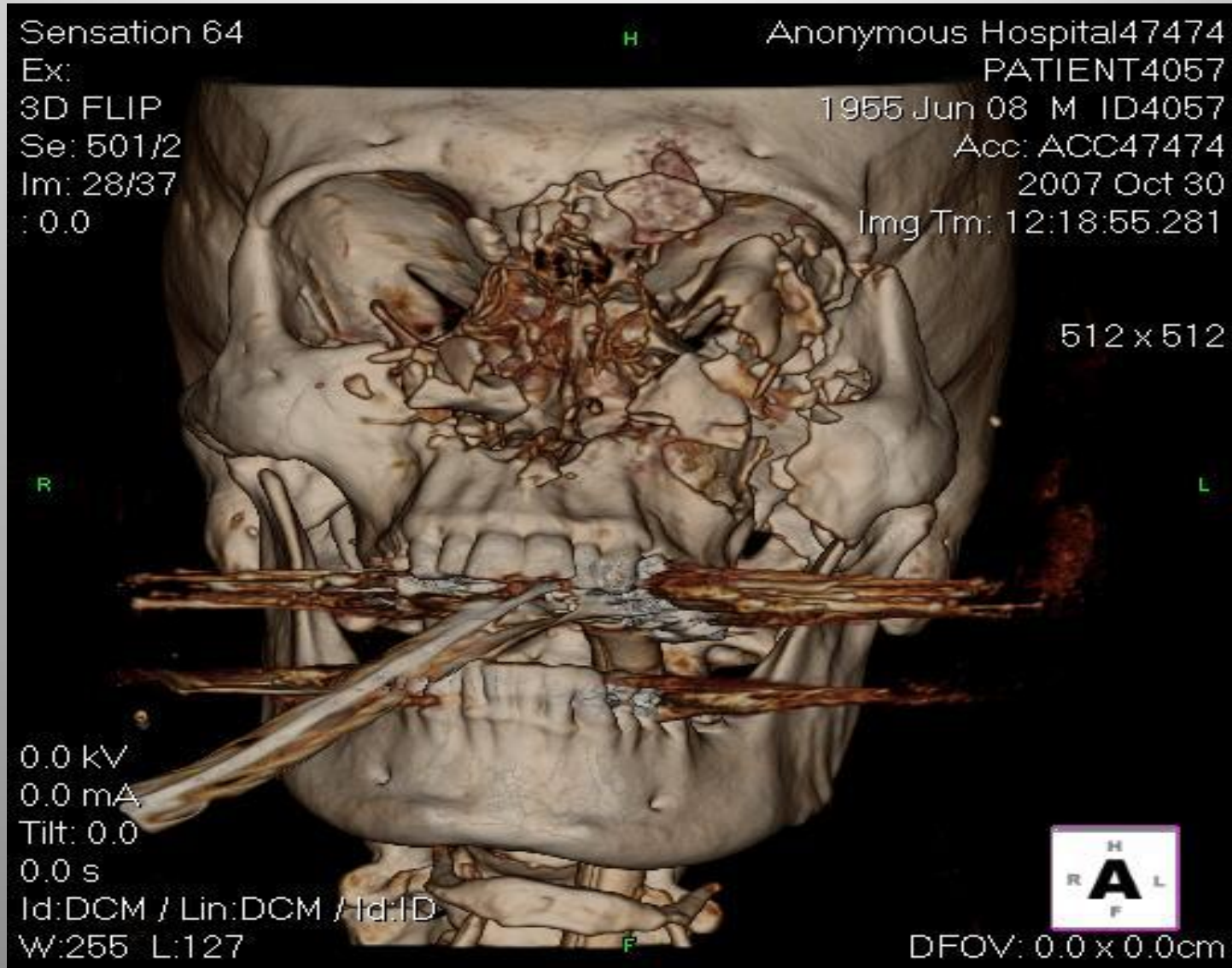

2009 Grizzly Attack



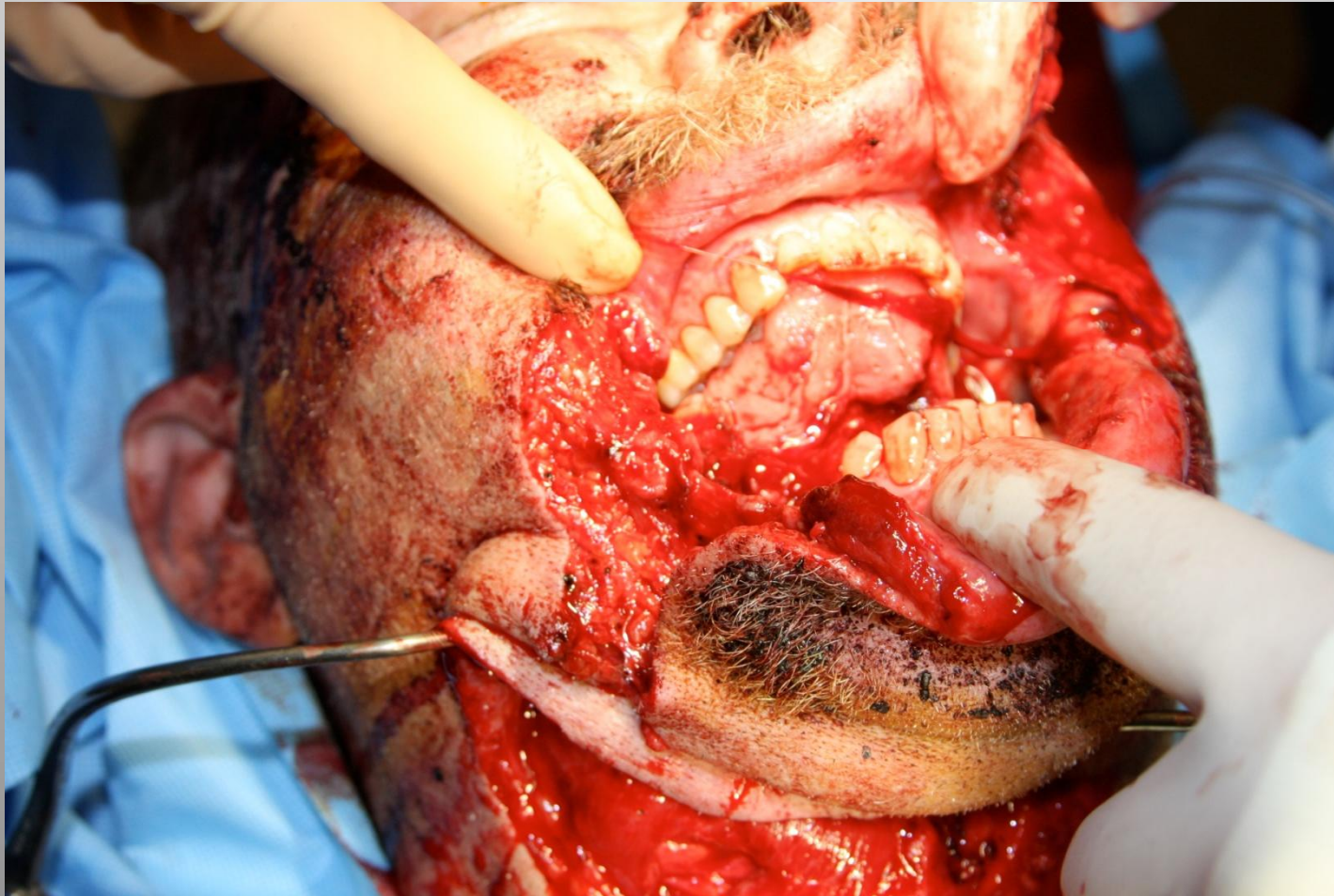

Platysmus Muscle Disruption



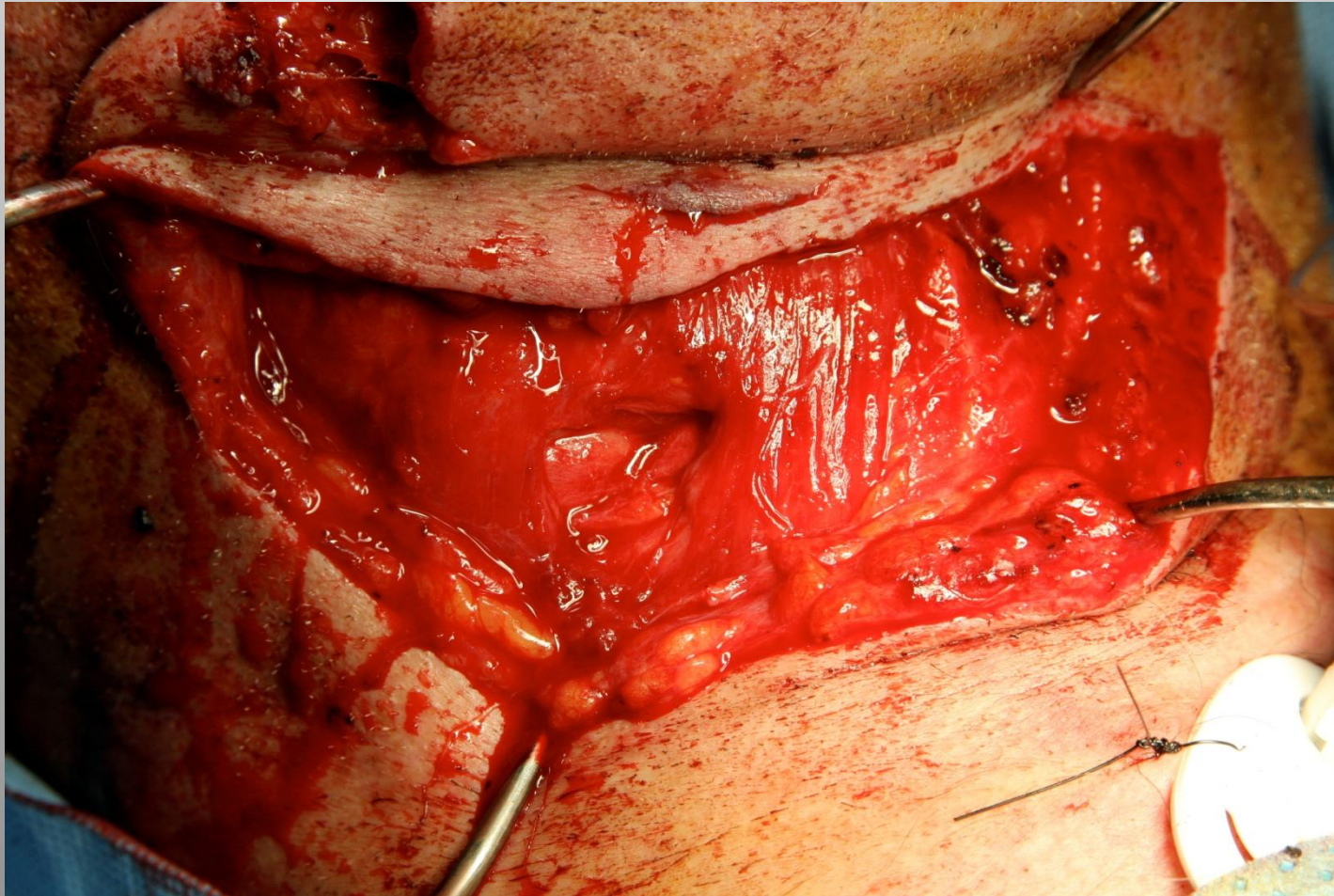

Final Disposition

- Fisherman
- Nature Lover
- Hunter
- Ordinary Citizen



Trauma Management

Always different Always the Same

- Airway
- Breathing
- Circulation

Questions?



For further information contact



- D.H. Angell, RN,
CFRN

dangell@billingsclinic.org

Billings Clinic MedFlight